

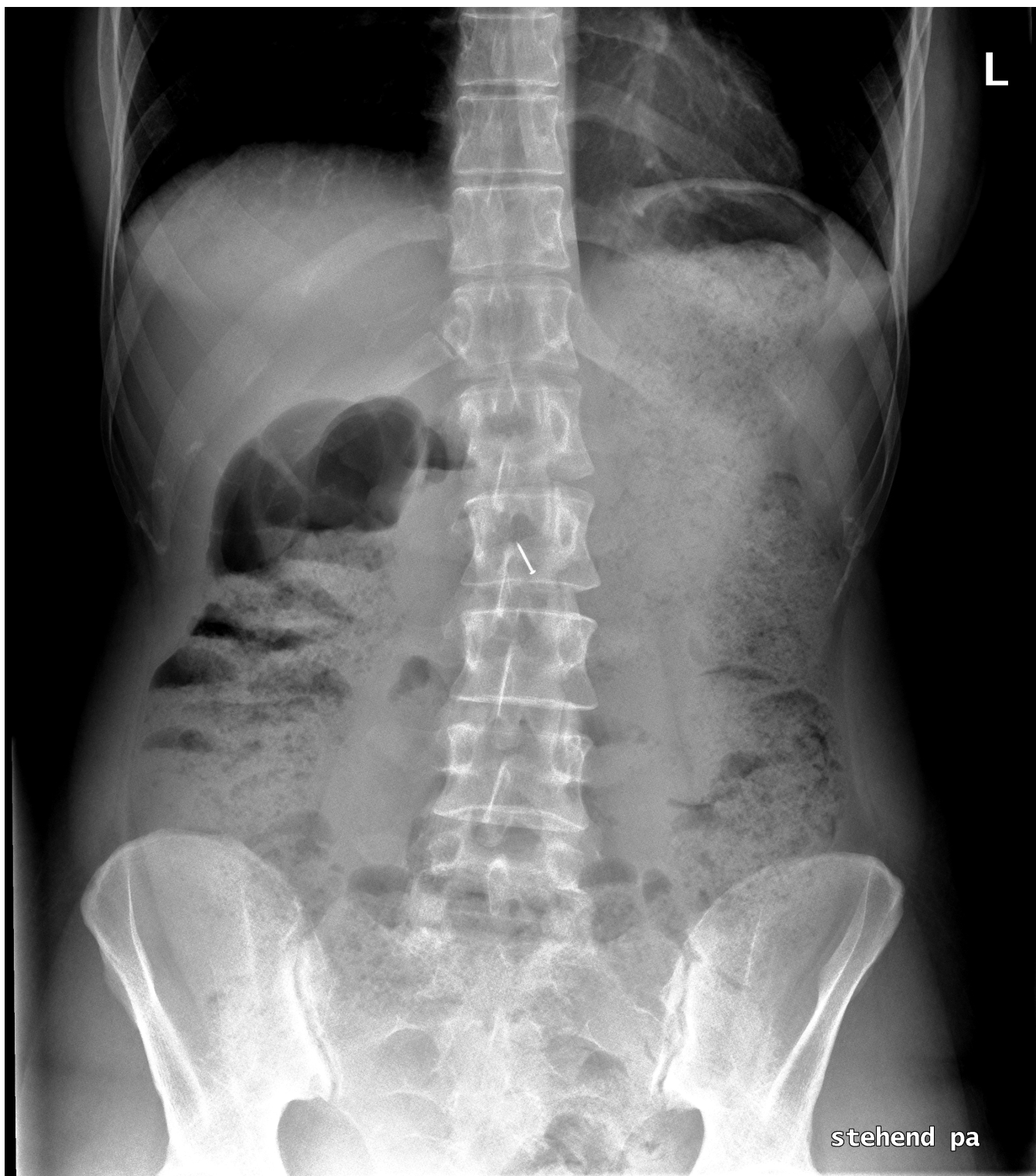


Image Number: 1

Patient Name:	JAQUES, OLIVIA MAG.	Patient ID:	07R5HGCGO
Patient DOB:	07/21/1986	Accession Number:	RA10001816629500
Modality:	CR	Description:	KR Abdomen leer, 2 Ebenen
Study Date:	08/05/2014 22:14:23.000000		